Axial CT scans of the pelvis showing a right indirect inguinal hernia. The hernia lies within the right inguinal canal and contains bowel as well as the cord structures

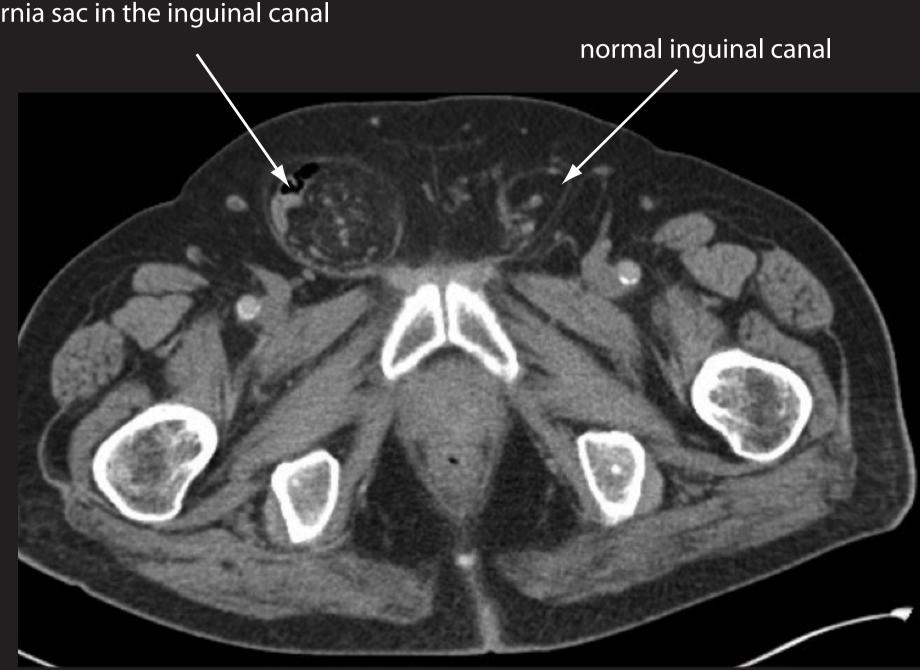

Air within the colon, itself within a hernia sac in the inguinal canal